Case LS3 53M

HCC on background of treated HCV. No additional stains



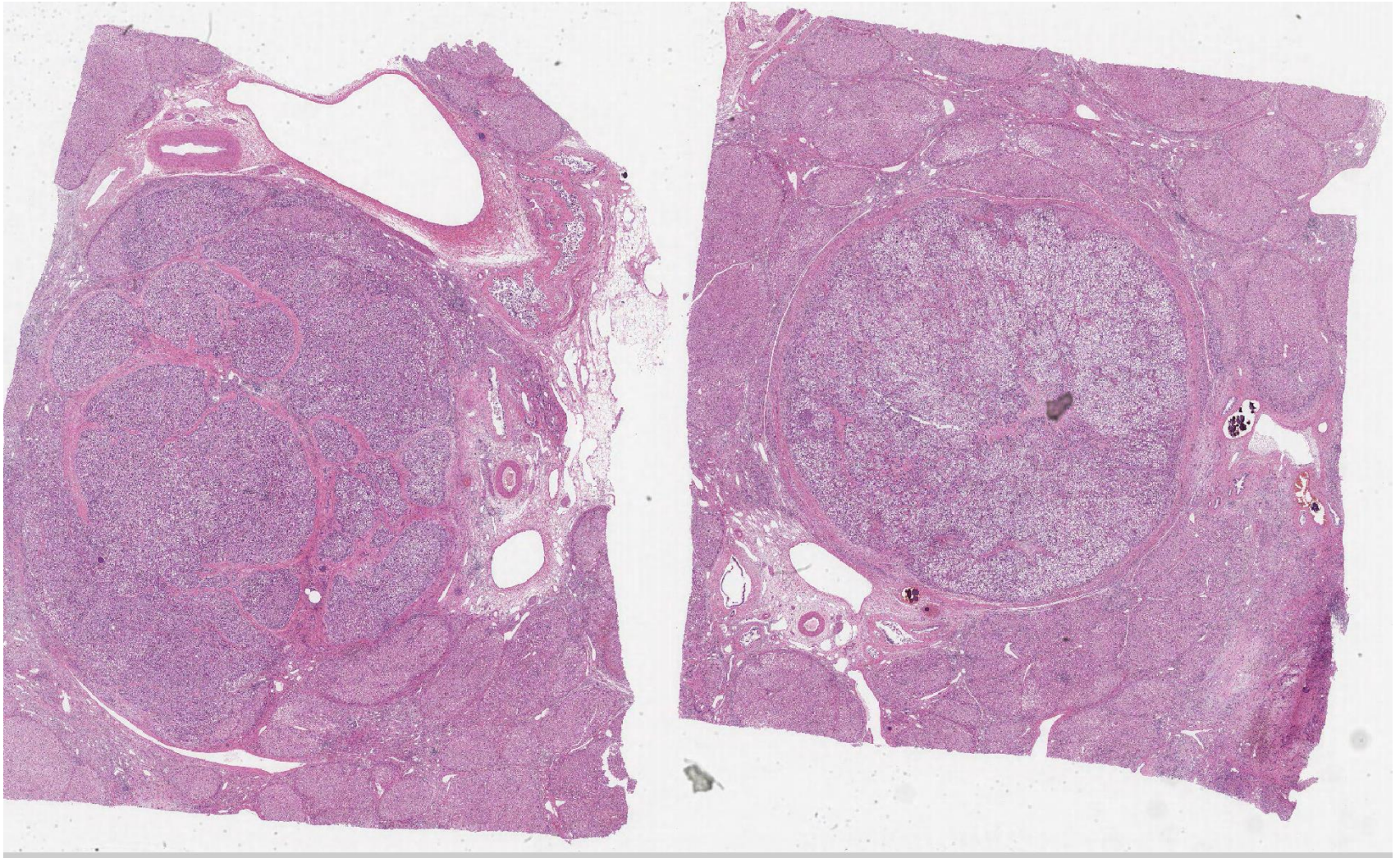

LS3



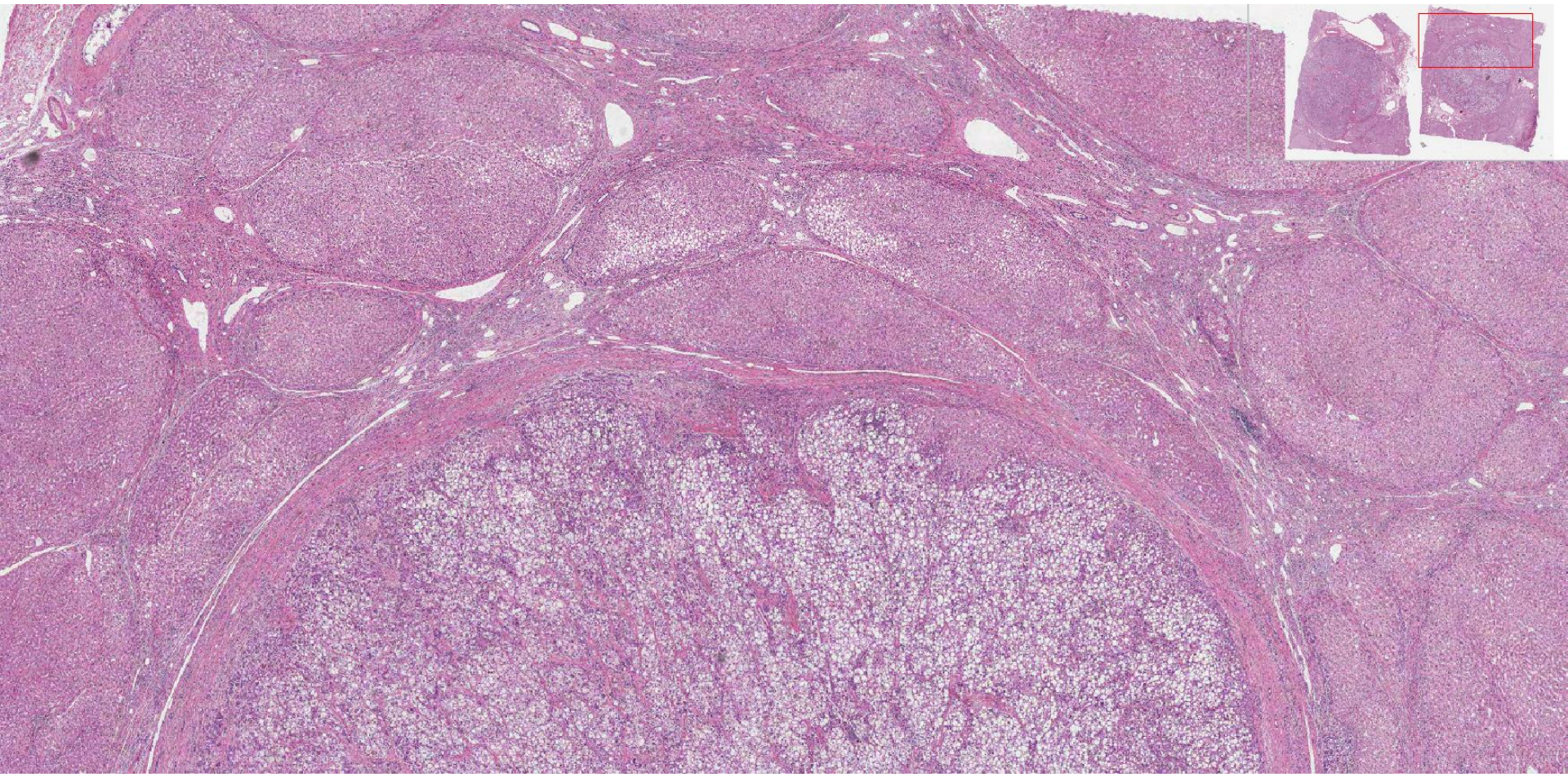

LS3



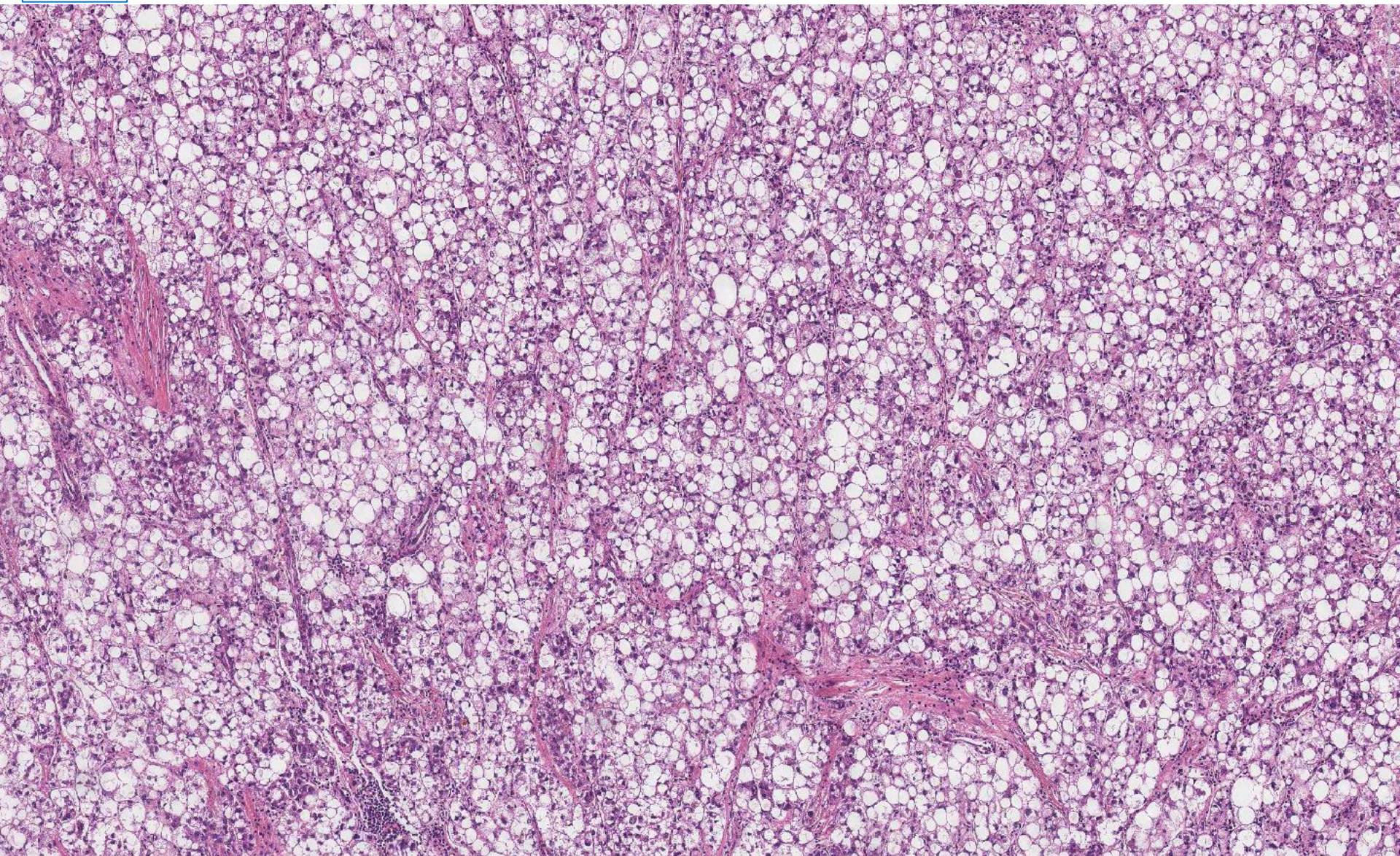

LS3



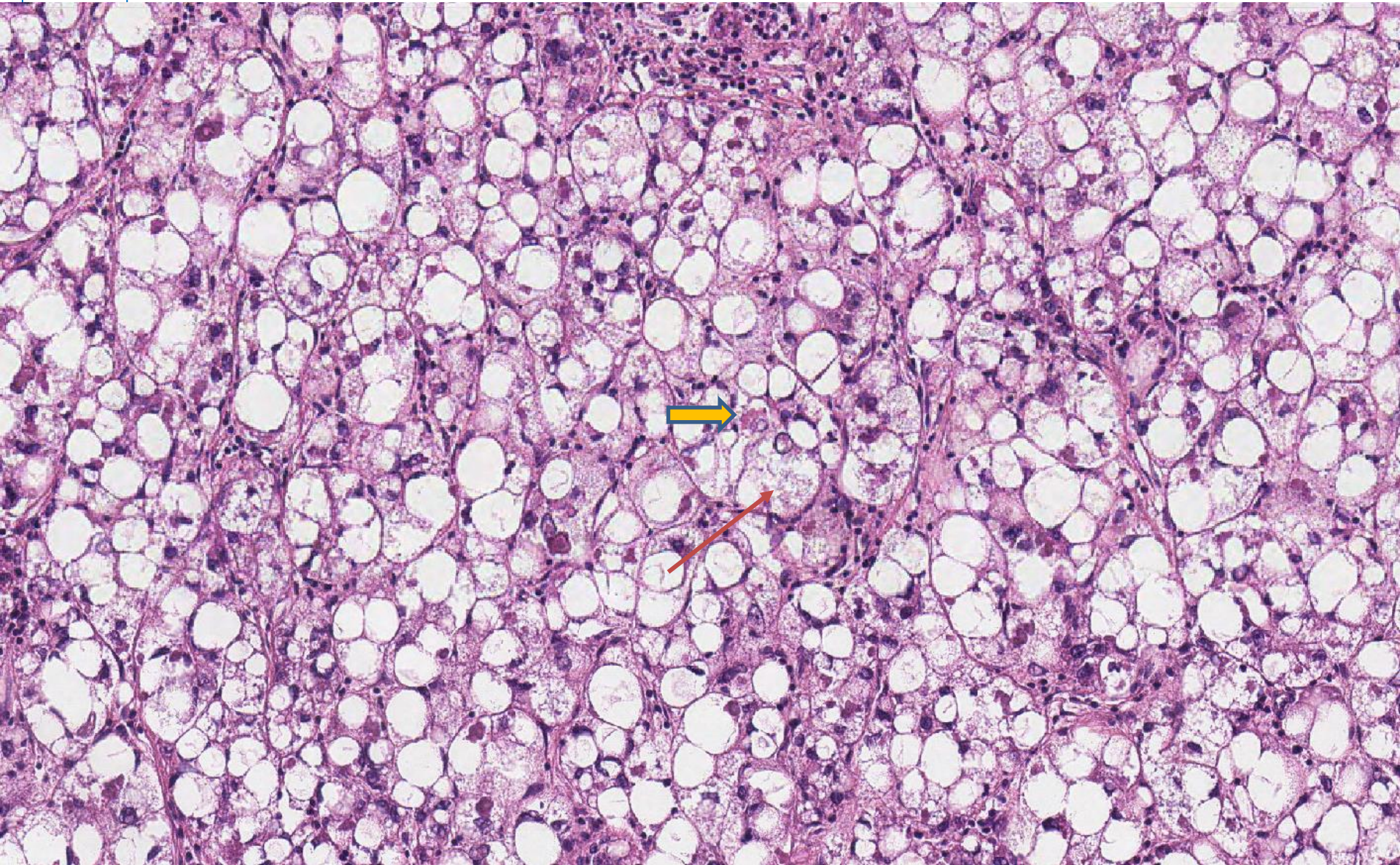

LS3



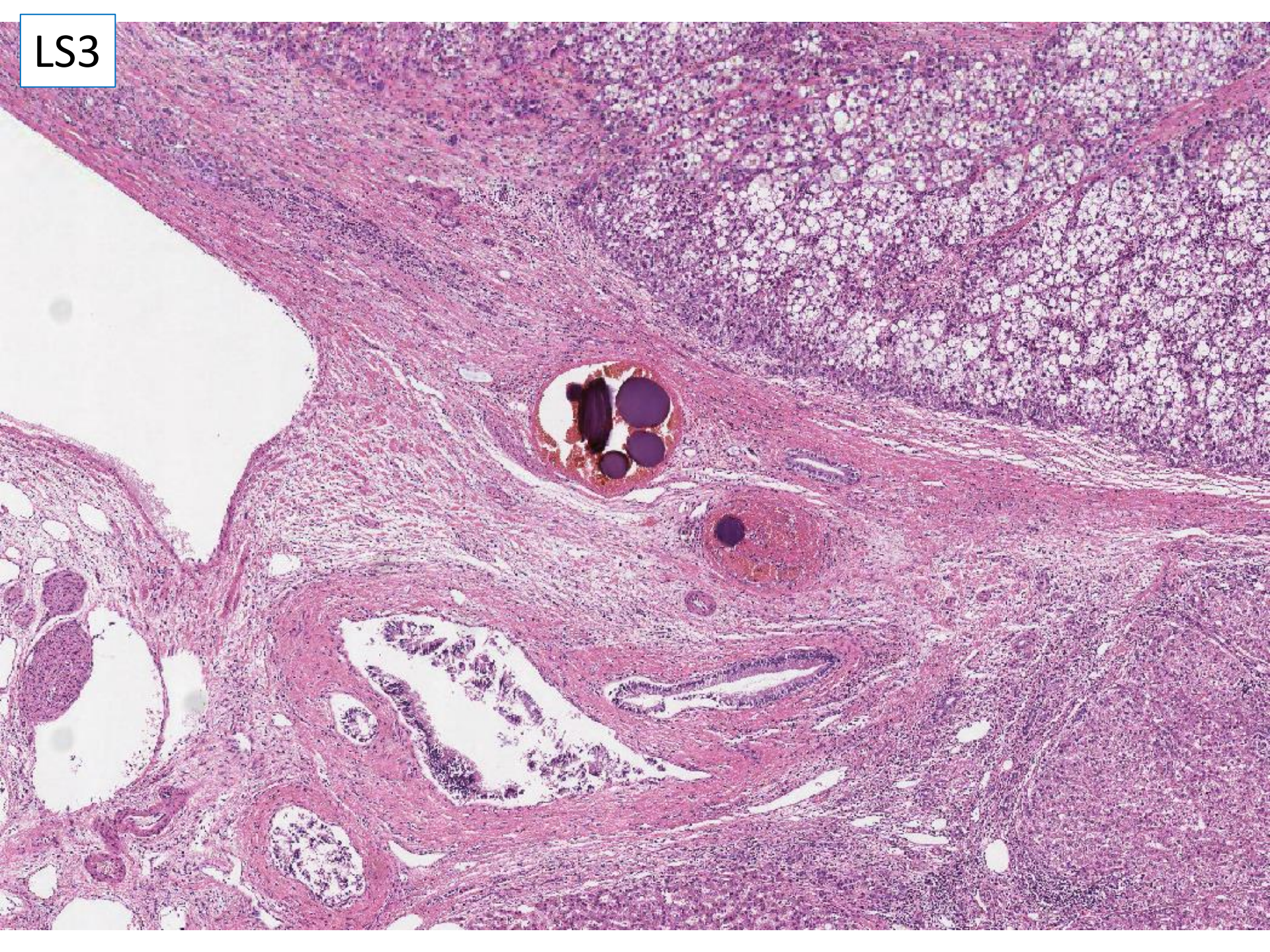

LS3



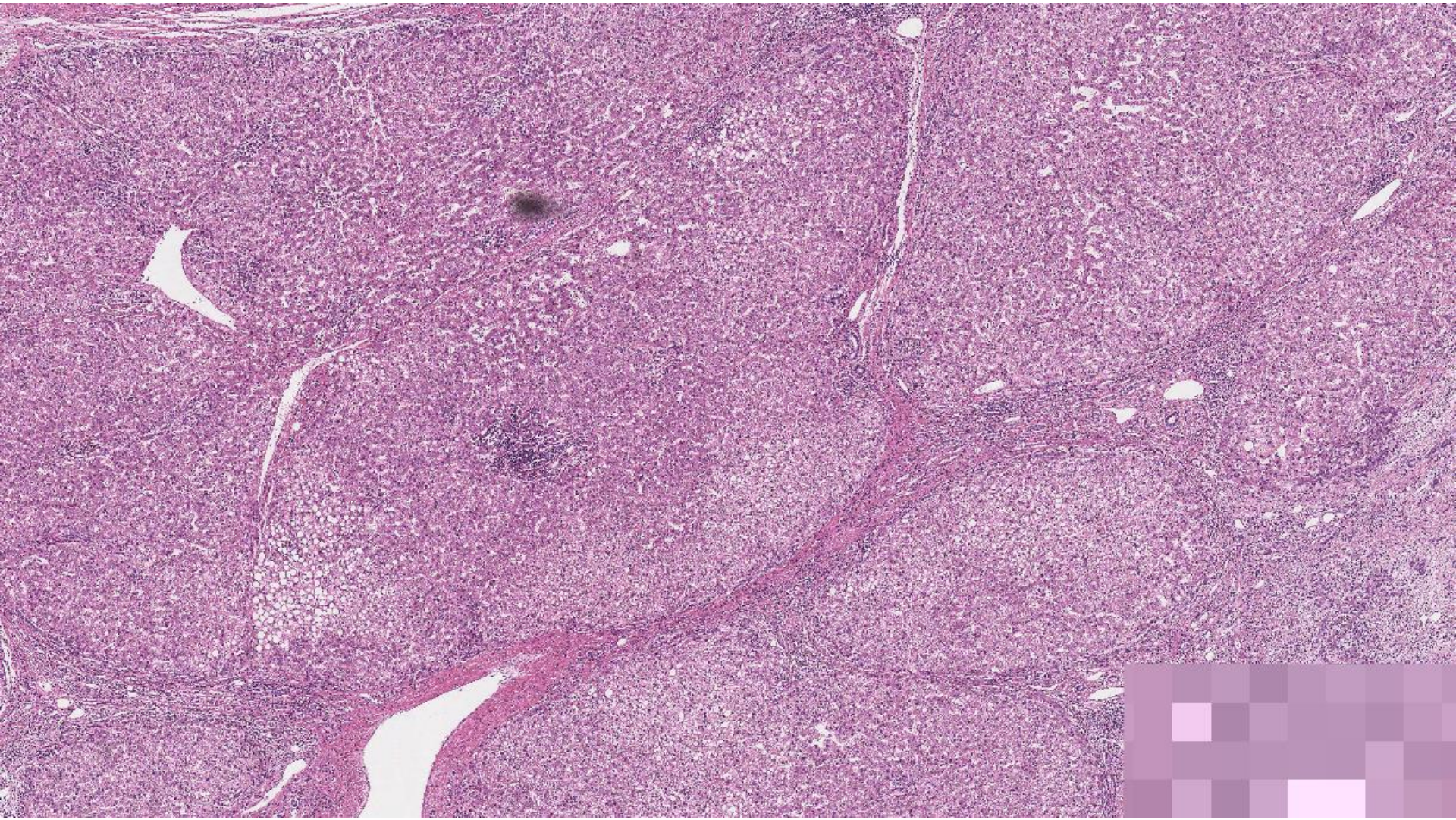

Case LS3 53M

HCC on background of treated HCV. No additional stains

A	Hepatocellular carcinoma arising in cirrhosis
B	Dysplastic nodule in cirrhosis
C	Hepatocellular carcinoma arising in normal liver
D	Focal nodular hyperplasia in cirrhosis
E	Metastatic deposit in a cirrhotic liver